# hand



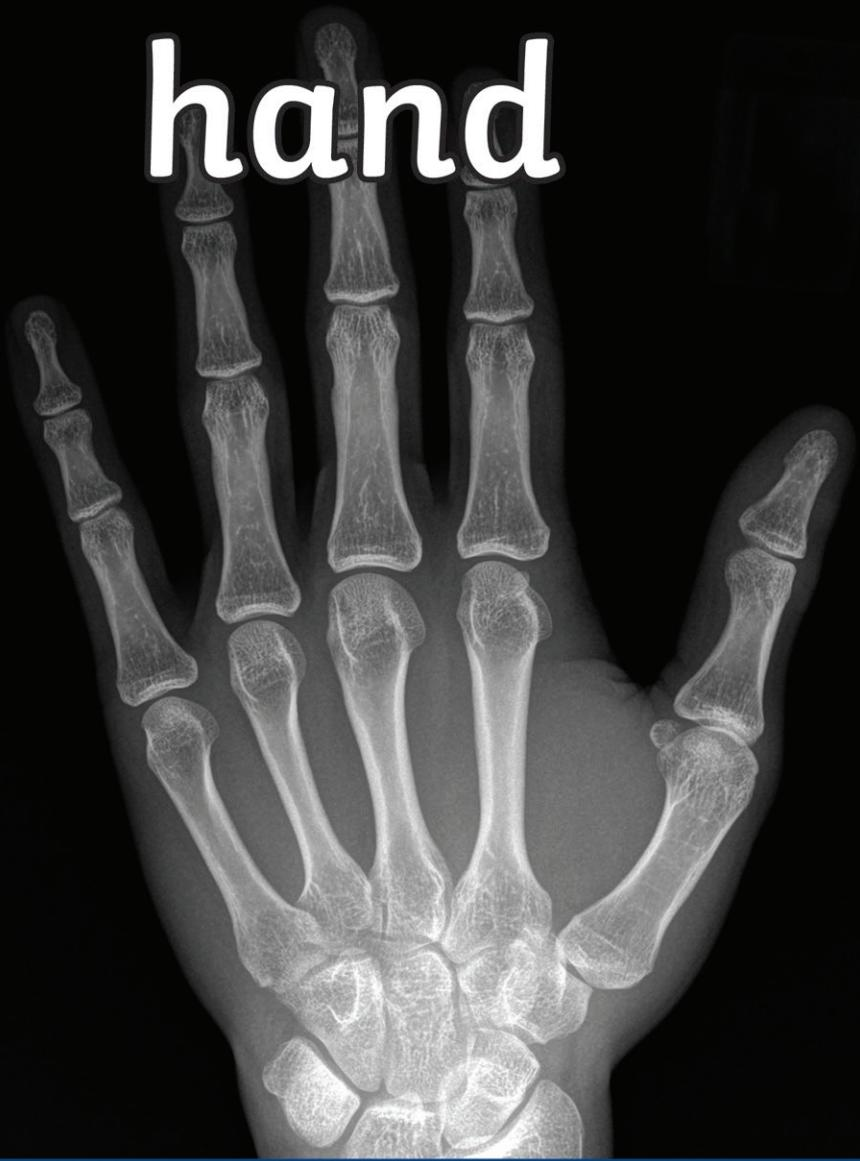

# mouth



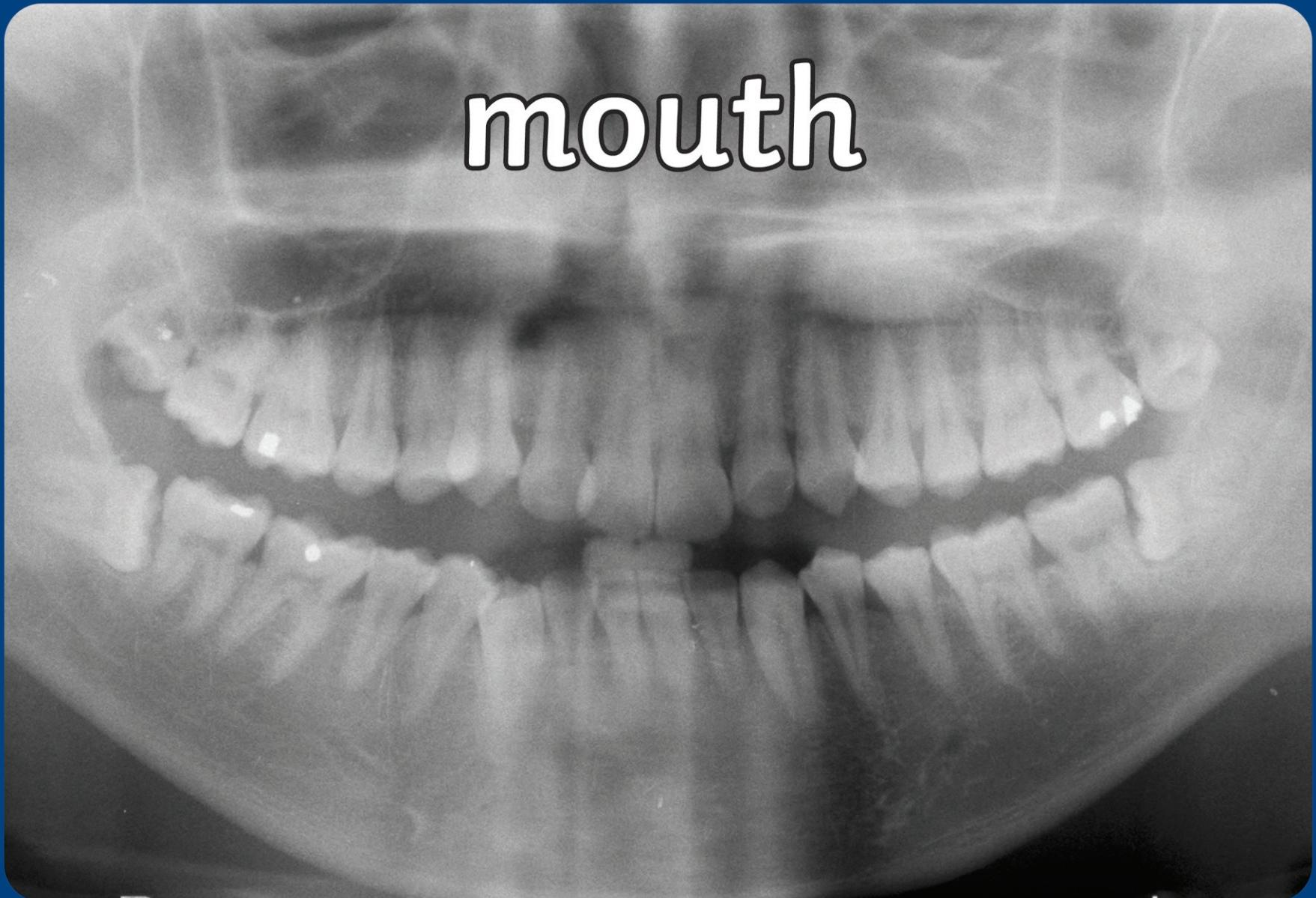

# head





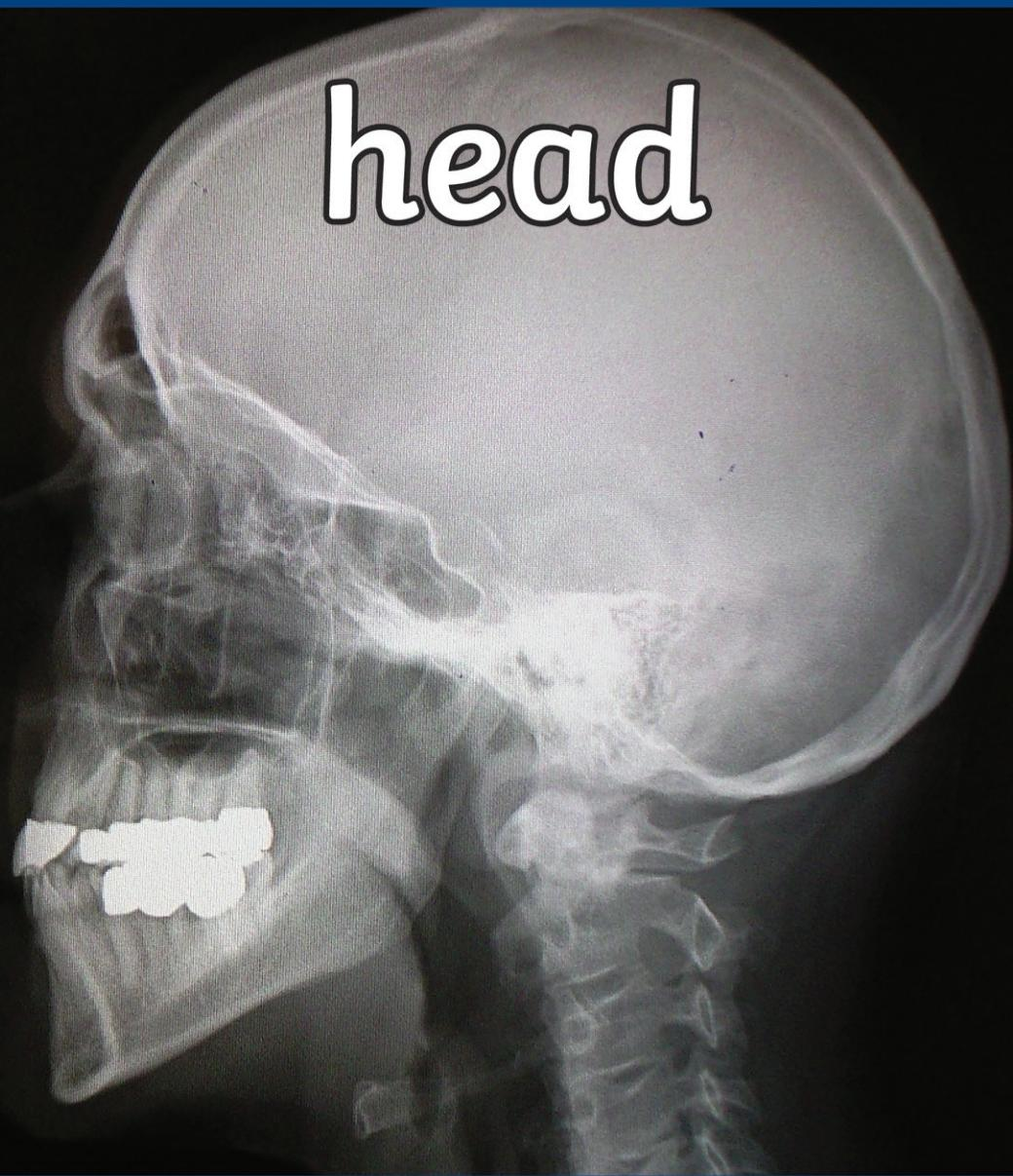

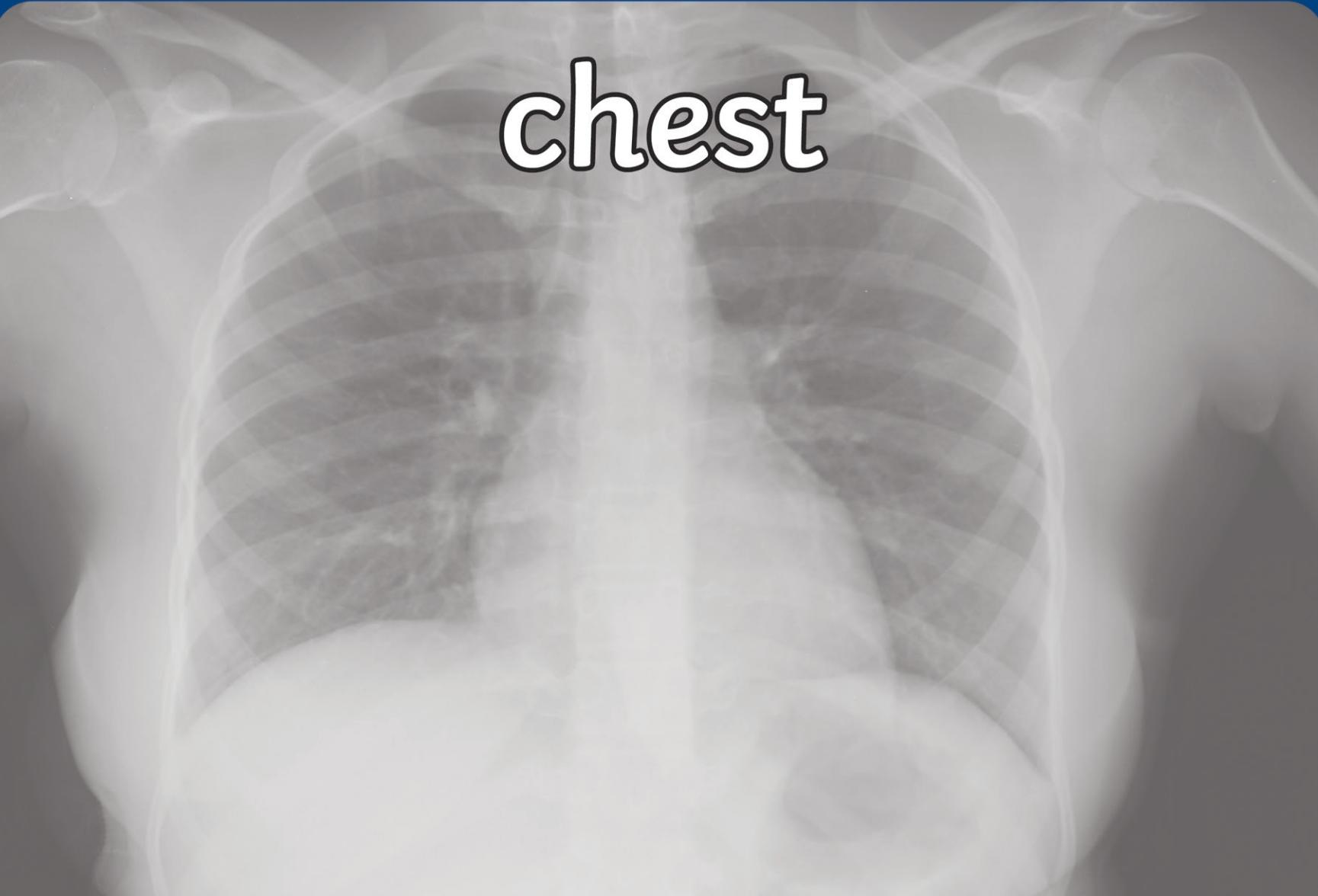

# chest



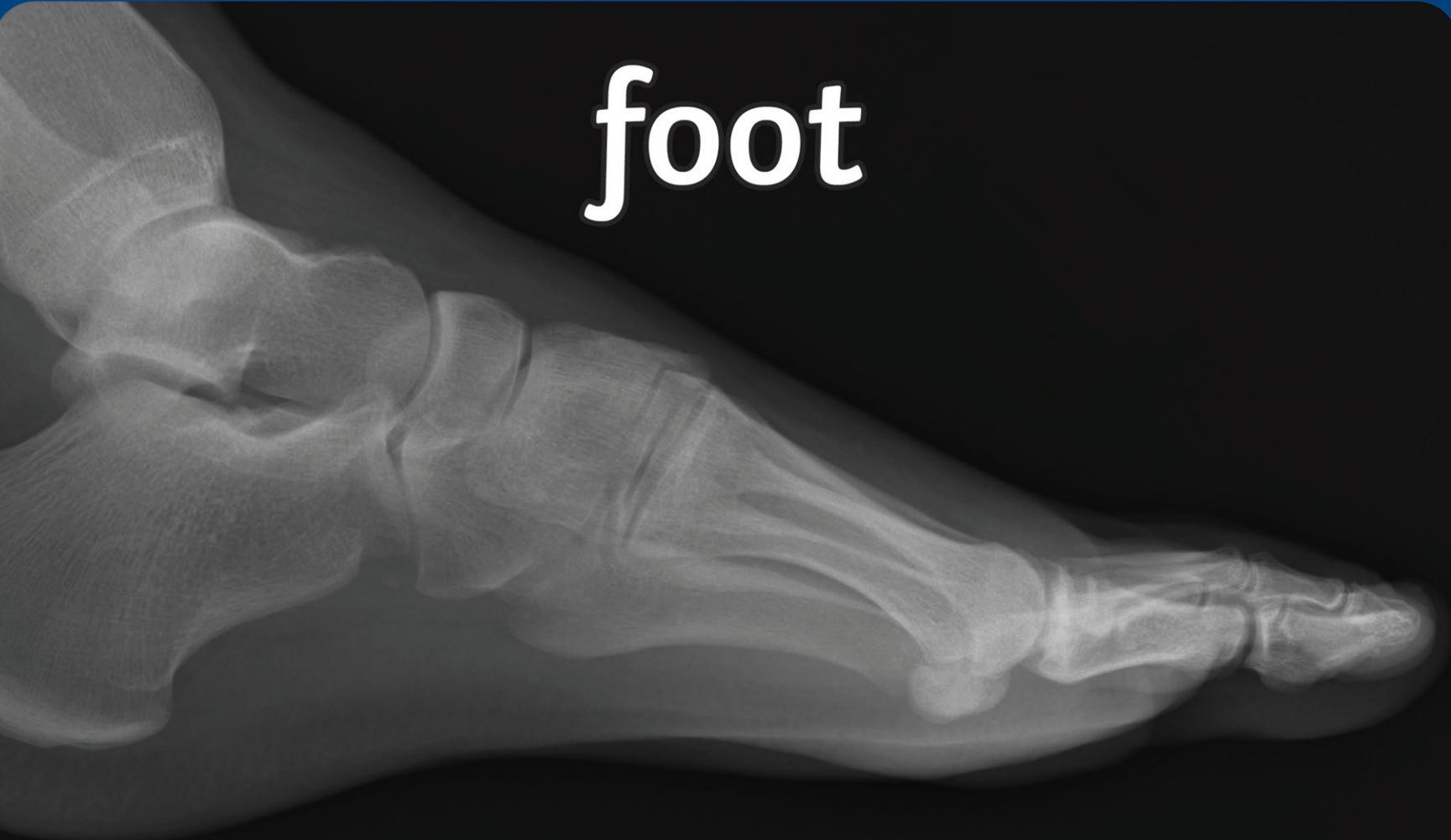

A grayscale X-ray photograph of a human foot, viewed from a side-on perspective. The image shows the complex arrangement of bones in the ankle, heel, and toes. The background is black, making the bone structures stand out.

# foot

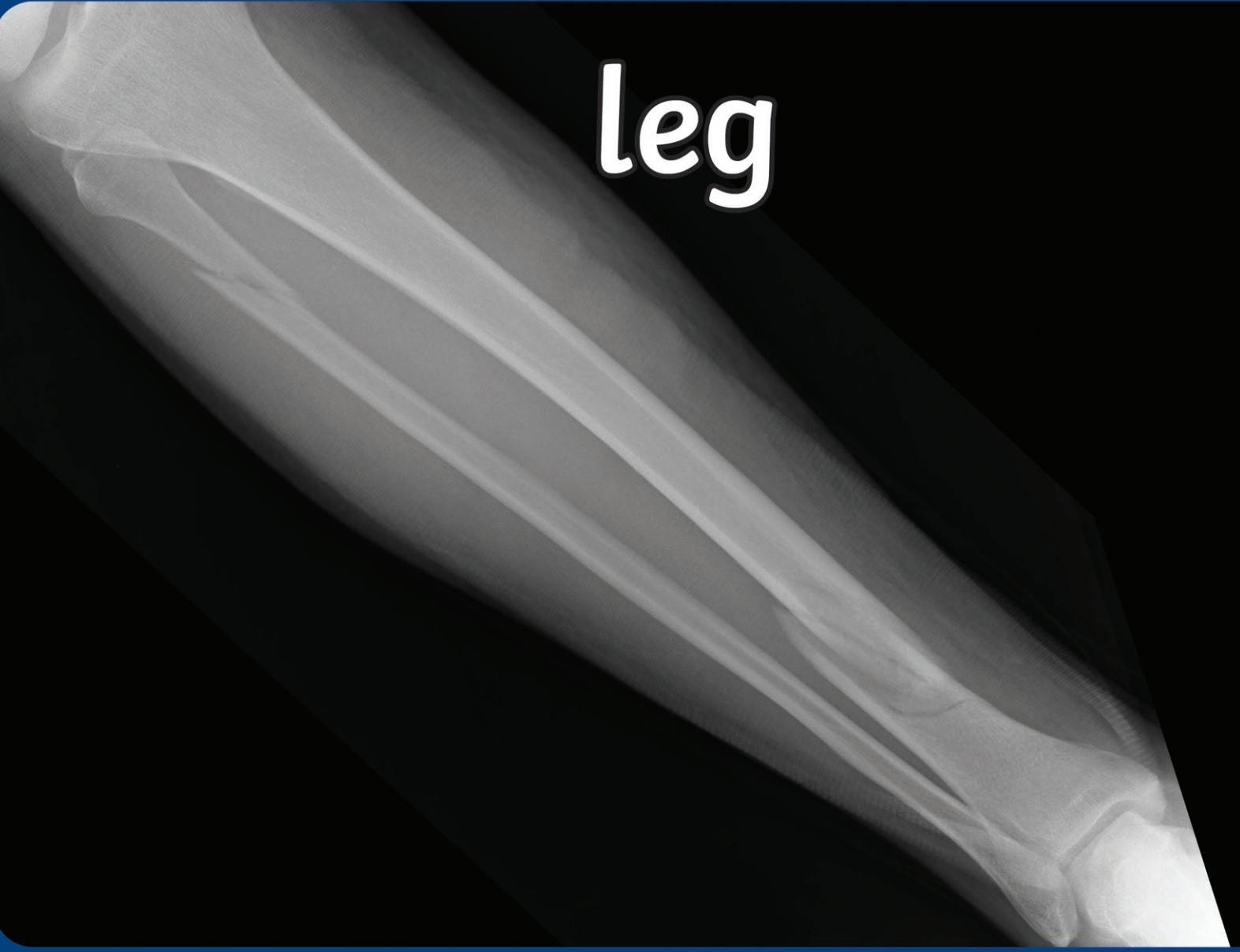

A black and white X-ray photograph of a human leg skeleton, viewed from the side. The image shows the femur, knee joint, tibia, and ankle joint. The background is dark, making the bone structure stand out.

leg



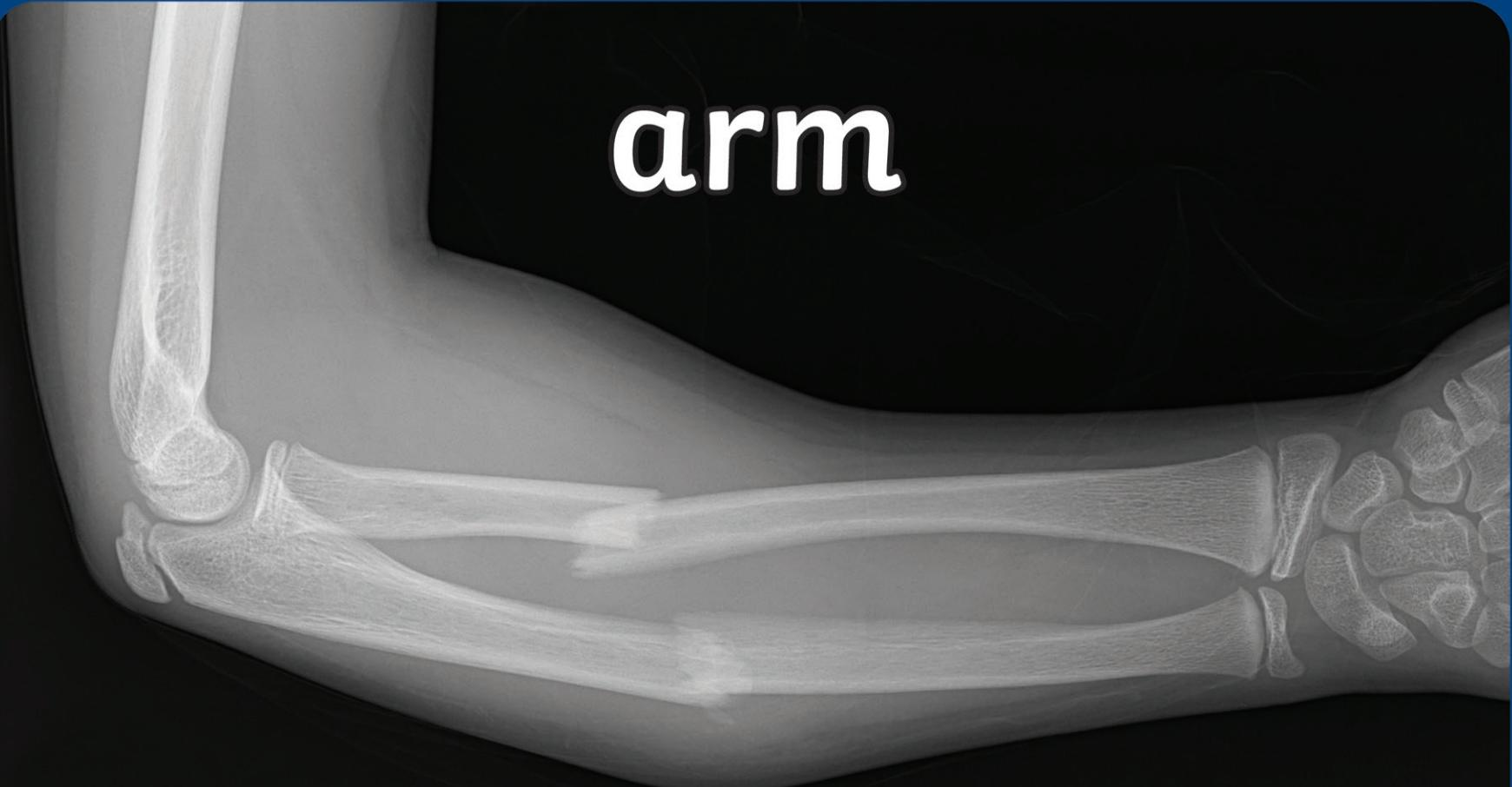

arm